# What is the best diagnosis?

- A. Spitz nevus
- B. Halo nevus
- C. Nevus of Ota
- D. Blue nevus
- E. Melanocytic matricoma

# Halo Nevus

Symmetric proliferation of melanocytes



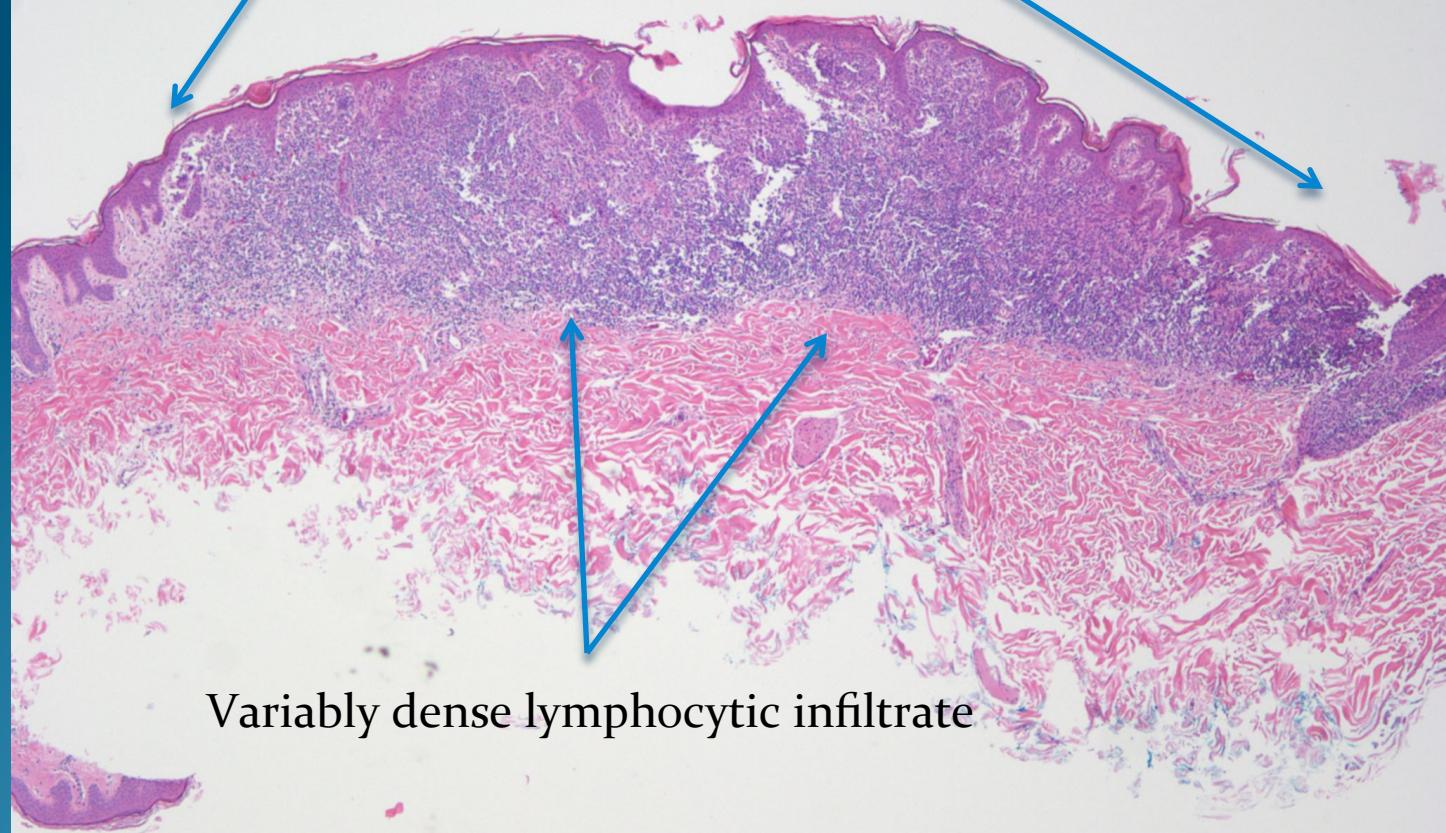

Variably dense lymphocytic infiltrate